Hematoma of Rectus Sheath Following Subcutaneous Enoxaparin Injection

Shahram Firoozbakhsh¹, Reza Parsaei², and Reyhaneh Jafarshad¹

¹Division of Pulmonary and Intensive Care Medicine, Tehran University of Medical Sciences, Tehran, Iran ²Department of General Surgery, Tehran University of Medical Sciences, Tehran, Iran

Received: 6 Feb. 2012; Received in revised form: 15 Mar 2012; Accepted: 4 Jan. 2013

Abstract- Anticoagulation drugs are frequently used to prevent deep vein thrombosis in high-risk patients. Subcutaneous low molecular weight heparin (LMWH) is increasingly used in both hospitalized patients and outpatient settings. This necessitates familiarity of both health care providers and patients with such treatment and vigilance on possible complications. Here we present a case of hematoma of rectus sheath that occurred following subcutaneous injection of enoxaparin and was successfully treated with conservative management. © 2013 Tehran University of Medical Sciences. All rights reserved. *Acta Medica Iranica*, 2013; 51(5): 334-336.

Kewwords: Complications; Enoxaparin; Hematoma; Management; Rectus sheath

Introduction

Hematoma of rectus sheath is an uncommon problem that mainly occurs in patients receiving anticoagulation therapy. It can be misdiagnosed since it can mimic an acute abdomen and although it mainly resolves by conservative management significant blood loss can occur that mandates intervention (1,2). Since subcutaneous enoxaparin is being used increasingly in both outpatient and inpatient setting familiarity of both health care providers and patients with such treatment and vigilance on possible complications is necessary we here present a case of hematoma of rectus sheath that occurred following subcutaneous injection of enoxaparin and was successfully treated with conservative management.

Case Report

A 52-year old woman presented to emergency department with complaint of progressive cough and dyspnea. She had been diagnosed to have COPD and was taking salbutamol and ipratropium bromide inhalation and oral prednisolone 30mg/day. She was well until two weeks before admission when she developed deteriorating cough and dyspnea. Echocardiography, chest CT-scan and lower limb duplex ultrasonography were performed during diagnostic work-up and patient ultimately was diagnosed with exacerbation of COPD and was placed on ceftriaxone, azithromycin, salbutamol, hydrocortisone and subcutaneous enoxaparin 60mg twice a day.

On sixth day of her stay the patient complained of sudden right abdominal pain and a surgery consultation was made. On examination right abdomen had significant tenderness and rigidity just lateral to midline. Swelling over area of tenderness was also noted. There was no tenderness or rigidity in other parts of abdomen. Lab data were as follows: WBC: 6600, Hb: 11.9 mg/dl, Platelets: 141000, PT: 15, INR: 1.5, PTT: 28.

Patient was hemodynamically stable. An abdominal ultrasonography was performed that reported a 12 in 5 cm hematoma in lower abdomen. Abdominopelvic CT-scan revealed massive hematoma within rectus sheath from hypogastrium up to right upper quadrant (Figure 1 and 2).

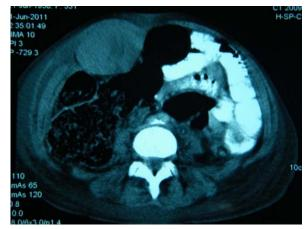

Figure 1. Computed tomography of abdomen showing hematoma within rectus sheath.

Corresponding Author: Reza Parsaei

Tel: +98 21 61192606, E-mail: parsaeir@irimc.org

Department of General surgery office, Imam Khomeini hospital, Keshavarz boulevard , Tehran , Iran.

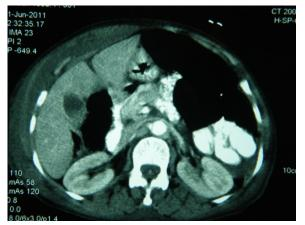

Figure 2. Extension of hematoma to upper abdomen.

Anticoagulant drugs were discontinued and patient was treated with bed rest, intravenous fluids and analgesics. Three days after onset of pain the hematoma showed expansion and marked ecchymosis were noted on overlying skin. Patient developed tachycardia and hemoglobin dropped from 11.9 mg/dl to the level of 10.4 mg/dl and then to 7.9 mg/dl.

Two units of packed cell were transfused and patient was closely monitored for hemodynamic status.

She remained well and stable thereafter and hemoglobin level reached 11 mg/dl without any further decline.

Pain and hematoma gradually subsided and the patient was discharged from hospital ten days after onset of abdominal pain.

Discussion

Hematoma of rectus sheath is an uncommon problem that mainly occurs in patients receiving anticoagulation therapy but it may happen following exercise, strain of abdomen- as chronic cough or constipation, or even spontaneously (1).

Incidence of hematoma of rectus sheath is reported to be increasing due to aging of population and increased use of anticoagulation drugs, two important predisposing factors (2).

Systemic anticoagulation drugs like warfarin and intravenous heparin have been described as risk factors of rectus sheath hematoma but there is reports that use of subcutaneous prophylactic enoxaparin have been associated with hematoma of the rectus sheath and other distant locations (3-5). Still the rectus sheath hematoma is a rare cause of abdominal pain and it can be easily overlooked.

Presenting symptom is pain and abdominal swelling may be detected in most but not all patients (7).

One must bear in mind hematoma of rectus sheath while evaluating a patient- especially an elderly- who is taking anticoagulants and complains of sudden abdominal pain. It can be suspected in physical examination by finding localized tenderness and swelling, most commonly unilateral and in right abdomen, ecchymosis of overlying skin if present is a highly suggestive finding (8,9).

Ultrasonography is the preferred initial imaging (10,11) that shows collection within abdominal wall but the CT-scan is imaging of choice that diagnoses all cases (8,11).

A classification of rectus sheath hematoma based on CT-scan findings and appropriate management of each class has been proposed (12).

Since the bleeding occurs within confined space of rectus fascia, most cases can be managed conservatively with bed rest, pain management and resuscitation. Blood transfusion may be needed to address significant blood loss that lead to a hematocrit drop.

Anticoagulant drugs are discontinued upon diagnosis but can be resumed after hematoma is controlled and patient is stable (13).

Course of hematoma of rectus muscle is not always self limited and severe blood loss leading to hemodynamic instability and even death has been occurred (3,14); so the patient must be closely monitored for possible failure of conservative treatment and necessity of intervention

Surgery with exploring hematoma and hemostasis or ligation of inferior epigastric artery has been performed for control of bleeding in patients unresponsive to conservative management (15).

Angiography and embolization is an non-invasive and effective method in controlling bleeding in refractory cases of rectus sheath hematoma and if available is intervention of choice (13,16). Albeit, none of this procedures was required in our case.

References

- 1. Cherry WB, Mueller PS. Rectus sheath hematoma. Review of 126 cases at a single institution. Medicine 2006;85(2):105-10.
- Fitzgerald JE, Fitzgerald LA, Anderson FE, Acheson AG. The changing nature of rectus sheath hematoma: case series and literature review. Int J Surg 2009;7(2):150-4.
- Kayrak M, Bacaksiz A, Yazici M. Is enoxaparin injection from abdominal wall safe in elderly people?: a fatal case of rectus sheath hematoma. Can Fam Physician 2008;54(9):1246-8.

- Sun PL, Lee YC, Chiu KC. Retroperitoneal hemorrhage caused by enoxaparin-induced spontaneous lumbar artery bleeding and treated by transcatheter arterial embolization: a case report. Cases J 2009;2:9375.
- Lissoway J, Booth A. Fatal retroperitoneal hematoma after enoxaparin administration in a patient with paroxysmal atrial flutter. Am J Health Syst Pharm 2010;67(10):806-9.
- Linhares MM, Lopes Filho GJ, Bruna PC, Ricca AB, Sato NY, Sacalabrini M: Spontaneous hematoma of the rectus abdominis sheath: a review of 177 cases with report of 7 personal cases. Int J Surg 1999;84(3):251-7.
- 7. All VM, Karnam SM, Kaushik M, Porter J. Spontaneous rectus sheath hematoma. West J Emerg Med.2010;11:76-9.
- Salemis NS, Gourgiotis S, Karalis G.Diagnostic evaluation and management of patients with rectus sheath hematoma: A retrospective study. Int J Surg 2010;8(4):290-3.
- Costello J, Wright J. Rectus sheath hematoma: a diagnostic dilemma? .Emerg Med J 2005;22:523-34.
- Klingler PJ, Wetscher G, Glaser K, Tschmelitsch J, Schmid T, Hinder RA.Use of ultrasound to differentiate rectus sheayh hematoma from other acute abdominal

disorders. Surg Endosc 1999;13(11):1129-34.

- 11. Moreno Galleo A, Aguayo JL, Flores B, Soria T, Hernández Q, Ortiz S, González-Costea R, Parrilla P.Ultrasonography and computed tomography reduces unnecessary surgery in abdominal rectus sheath hematoma. Br J Surg 1997;84(4):1295-7.
- Berna JD, Garcia-medina V, Guirao J, Garcia medina J. Rectus sheath hematoma: Diagnostic classification by CT. Abdom Imaging 1996;21(1):62-4.
- Osinbowale O, Bartholomew JR. Rectus sheath hematoma .Vasc Med 2008;13(4):275-9.
- 14. Crooke B, Callaway LK. Fatal haemorrhage associated with enoxaparin. Intern Med J 2007;37(3):207-8.
- Mantelas M, Katsiki N, Antonitsis P, Kyurdzhieva E, Mikhailidis DP, Hatzitolios A. Rectus Sheath Hematoma: A Simplified Emergency Surgical Approach. Open Cardiovasc Med J 2011;5:4-5.
- 16. Rimola J, Perendreu J, Falcó J, Fortuño JR, Massuet A, Branera J. Percutaneous arterial embolization in the management of rectus sheath hematoma. AJR Am J Roentgenol 2007;188(6):497-502.