Synergistic Effect of Honey and Propolis on Cutaneous Wound Healing in Rats

Nasrin Takzaree¹, Abbas Hadjiakhondi², Gholamreza Hassanzadeh³, Mohammad Reza Rouini⁴,

and Azadeh Manayi⁵

¹ Department of Anatomy and Medicinal Plants Research Center, School of Medicine, Tehran University of Medical Sciences, Tehran, Iran ² Department of Pharmacognosy and Medicinal Plants Research Center, School of Pharmacy, Tehran University of Medical Sciences, Tehran, Iran ³ Department of Anatomy, School of Medicine, Tehran University of Medical Sciences, Tehran, Iran

⁴ Department of Pharmaceutics, School of Pharmacy, Tehran University of Medical Sciences, Tehran, Iran

⁵ Medicinal Plants Research Center, School of Pharmacy, Tehran University of Medical Sciences, Tehran, Iran

Received: 20 Dec. 2014; Accepted: 15 May 2015

Abstract- Accelerating wound healing is now considered as a principle clinical treatment and increasing the quality and speed of healing which has always been emphasized by the scientists. Propolis and honey are natural bee products with wide range of biological and medicinal properties. This study was aimed to determine the synergistic effect of honey and propolis in wound healing of rat skin. A total of 75 Wistar rats weighing 200-250 gr were placed under general anesthesia and sterile conditions. Then a square shape wound with 1.5*1.5 mm dimension was made on the back of the neck. Animals were randomly divided into control, honey, propolis, combined honey propolis and phenytoin 1% groups, respectively. Rats were randomly divided into the following groups: 4th, 7th and, 14th days of treatment in each period of study. Wound area in the experimental group was covered once daily with a fixed amount of thyme honey, propolis, propolis and honey and phenytoin cream (1%), the control group did not receive any treatment. For histological studies, during the fourth, seventh and fourteenth day's rats were sacrificed and samples were taken from the wound and adjacent skin. After histological staining fibroblast, neutrophils, macrophages and vascular sections were counted in the wound bed. The macroscopic and microscopic evaluations showed that the percentage of wound healing on different days in the experimental and control groups were significant (P<0.05). The macroscopic and microscopic evaluation showed that the percentage of wound healing on different days in combined propolis and honey experimental group was significantly different from the control group (Multivariate ANOVA test) (P<0.05). Combined application of propolis and honey on the open wound healing in rats has a synergistic effect.

© 2016 Tehran University of Medical Sciences. All rights reserved.

Acta Med Iran, 2016;54(4):233-239.

Keywords: Open cutaneous wound; Healing; Honey; Propolis; Synergism; Rats

Introduction

Application of natural ingredients and herbs for treating ulcers has been in the history of human life for long times. In recent years, the application of chemical and synthetic drugs has become extremely popular but revealed shortcomings, limitations, and adverse effects in some cases caused inclination to natural ingredients and medicinal plants (1). On the other hand, due to the lack of an effective drug for the treatment of wounds, the effects of medicinal herbs and natural ingredients for healing in the shortest time with the least complication is necessary. Honey was used many years ago for the treatment of infected wounds even before bacteria were discovered (2). The greatest characteristic of honey is its antimicrobial effect. Mechanism of this action is in relation to high osmolarity, acidity, presence of hydrogen peroxide inhibitors, flavonoids, and phenolic acids (3). The concentration of hydrogen peroxide in honey is 1 mmol/L, which is released slowly into wound bed and plays an important role in the elimination of microbial agents. Hydrogen peroxide with its insulinlike effect influences the cells involved in the healing and cause angiogenesis (4-7). Fibroblasts cells are an important part of wound repair because as cells proliferate in the wound, collagen emerges and results in faster wound healing (2,8). Acidic PH of honey along with its osmotic effects stimulates the activity of

Corresponding Author: Gh.R. Hassanzadeh

Department of Anatomy, School of Medicine, Tehran University of Medical Sciences, Tehran, Iran

Tel: +98 21 88953008, Fax: +98 21 88953008, E-mail address: Hassanzadeh@tums.ac.ir

Synergistic effect of honey and propolis

phagocytes and lymphocytes in the wound and increases the other antibacterial components (9,10). Proline in honey with antioxidant activity prevents the formation of free radicals, and it is responsible for antiinflammatory effects of honey (11,12). Combinations of various properties of honey enhance angiogenesis, granulation, and epithelialization and finally accelerate the wound healing (13-16). Propolis is a bee product and a substance like wax. It is a resin made by bees collected from the nectar of buds, trees gum and various plants (17). Antibacterial and anti-fungal properties of propolis have been proven in various studies (18). Propolis contains high amounts of vitamins, especially vitamin B complex, vitamin C, vitamin E, and provitamin A (19). They also contain mineral elements like copper, iron, calcium, zinc, cobalt, and potassium. The biological activity of Propolis is mainly due to the some substances such as flavonoids, terpenes, caffeic acids, phenolic, and esters (20). Propolis is applied for antimicrobial activities against the widest range of microorganisms. They include bacteria, fungi, and viruses as well. They play an important role for anti-inflammatory activity (21), numbness, healing, as antioxidant, and anti-tumor lesion restoration (22,23). There were reports of synergistic effects between propolis chemistry of antibiotics. Sometimes they will increase antibacterial effect several-fold (24,25). Multiple properties of honey and Propolis like anti-bacterial and healing have been proven in many studies. The aim of this study was to investigate the synergistic effect of honey and Propolis in the open wound healing process in rats.

Materials and Methods

Animals

This experimental study was designed on 75 adult male Wistar rats weighing 200-250 g and ages were between 3-4 months. They were placed in individual cages during the study period. Twelve hours of darkness and 12 hours of light were available, and also, they had ready access to water and food. The animals were randomly divided into control, honey, Propolis, combined honey Propolis and phenytoin cream 1 % (Positive control group), respectively. Rats were randomly divided into the following groups: 4th, 7th and, 14th days of treatment in each period of study.

Surgical method

On the day of surgery, rats were anesthetized with intraperitoneal injection of ketamine hydrochloride (Under the trademark Calypsol, Company's product of Gedeon Richter, Germany) at a dose 50 mg/kg and diazepam (company's product Kimidarou, Iran) at a dose of 4.5mg /kg. Their neck hairs were shaved and incised under sterile conditions. Incisions were made with 1/5*1/5mm dimensions and full-thickness sections of the skin were taken. Surgery day was considered as day zero. After surgery the wound was washed with saline and its surface was covered with a fixed amount of honey thyme, Propolis and the combination of honey propolis and phenytoin cream 1%. The control group did not receive any treatment.

Honey

Mono flower honey was collected from the nectar of thymus plants in late spring from the mountainous region of Damavand in Iran. For isolation of impurity, honey was passed from 0.5 mm Whatman filter at 25-30°C temperature. The high temperature was not used in any way because the high heat causes loss of useful compounds of honey such as proline amino acid. This honey had less than 10% water and more than 90% sugar and was transferred within dark lid dish Pharmacognosy to Faculty of Pharmacy Tehran University research laboratory. Analysis of honey was done at biochemistry lab and revealed TDS 84.5, moisture 15, pH 3.85, glucose 40%, fructose 35.5%, sucrose 3% and contained some amount of Na, Mg, K, Ca, Mn, Cu, and Zn. The purity of the honey was 90 percent. Honey and propolis were mixed by a string with the vortex.

Wound healing assay

Wounds on different days were measured by transparent sheet, and the recovery percentage was evaluated with following formula: Recovery percentage = Wound surface on the first day – wound surface on day X * 100

Wound surface on the first day

X= day of wound surface measurement

Histological study

After completion of treatment, animals were sacrificed, and tissue samples were prepared. Samples were stained with H & E and specific Masson's trichrome to assess the density of collagen fibers. A light microscope was used CX31-OLYMPUS Japan with magnification field 40*/0.65. Ten areas on the wounds bed were investigated and evaluated. In microscopic examination, fibroblast cells, neutrophils, macrophages and vascular sections in the wound bed were counted using the Image tools 3 software.

Statistical analysis

The data were analyzed using Multivariate ANOVA test by using SPSS Version 21, and a *P* value<0.05 was significant.

Propolis preparation

In this study, alcohol extraction was performed according to Berretta *et al.*, procedure. Firstly large components of propolis were chopped into small pieces and then 25 g of it were mixed with 250 ml of 80% ethanol and shaken for 48 hours at room temperature in a horizontal plane (150 rpm). The alcoholic extract obtained by Whatman filter paper 42 scores, extraction was done twice and with the assistance of smooth rotary alcohol evaporate finally pure alcohol was extracted.

Then pure alcoholic extract was obtained by weighing and solution 10% (weight to volume) in alcohol 80 $^{\circ}$ (Merck, Germany) they were kept in dark glass containers until preparation time in 4 $^{\circ}$ C temperature (20).

Results

Wound healing process was assessed by the microscopic and macroscopic study. In the macroscopic study, sizes of lesions were measured on different days (in the 3^{rd} , 5^{th} , 7^{th} , 9^{th} , 11^{th} and 13^{th} days of study) (Table1).

days of study (P≤0.05)						
Day	C	Wound Area	Wound improve			
	Groups	Mean±SE	Mean±SE			
	Control	3.14±.02	1.95±.42			
3 th Day	Honey	$2.40 \pm .01$	25.09±.38			
	Propolis	$2.53 \pm .04$	20.87±1.36			
	Honey + Propolis	$2.15 \pm .02$	32.81±.70			
	Phenytoin	$2.69 \pm .03$	$15.94 \pm .92$			
5 th Day	Control	$3.09 \pm .02$	3.43±.77			
	Honey	$2.07 \pm .03$	35.18±.98			
	Propolis	2.41±.02	24.55±.66			
	Honey + Propolis	$1.98 \pm .04$	38.00±1.11			
	Phenytoin	2.47±.03	22.87±.94			
7 th Day	Control	$3.04 \pm .02$	5.00±.77			
	Honey	$1.90 \pm .02$	$40.62 \pm .52$			
	Propolis	2.30±.03	28.16±1.09			
	Honey + Propolis	$1.78 \pm .01$	44.25±.16			
	Phenytoin	$2.28 \pm .02$	28.68±.48			
9 th Day	Control	$2.81 \pm .01$	12.06±.19			
	Honey	1.60±.03	$50.06 \pm .96$			
	Propolis	Propolis 2.02±.04				
	Honey + Propolis	Ioney + Propolis $1.30\pm.00$ 59.				
	Phenytoin	$2.01 \pm .07$	37.18±2.16			
11 th Day	Control	$2.58 \pm .04$	19.37±1.17			
	Honey	$1.09 \pm .02$	65.86±.73			
	Propolis	$1.70 \pm .01$	47.12±.15			
	Honey + Propolis	$1.04 \pm .05$	67.42±1.62			
	Phenytoin	$1.69 \pm .01$	47.31±.41			
13 th Day	Control	$2.05 \pm .05$	35.81±1.44			
	Honey	$1.06 \pm .04$	66.86±1.30			
	Propolis	$1.50 \pm .01$	$53.18 \pm .33$			
	Honey + Propolis	.80±.03	$74.93 \pm .84$			
	Phenytoin	$1.55 \pm .04$	51.50±1.35			
Between-Groups <i>P</i> -value		< 0.000001	< 0.000001			
Within-Grou	ups (time) <i>P</i> -value	< 0.000001	< 0.000001			
	os ANOVA <i>P</i> -value	< 0.000001	< 0.000001			

Table 1. Comparing wound surface and wound recovery in all study groups in the 3rd, 5th, 7th, 9th, 11th and 13th

In comparison, between lesion surface and percentage of wound healing, there was a significant difference between synergic honey propolis combined experimental group and control group (Figure1 and Table1).

Synergistic effect of honey and propolis

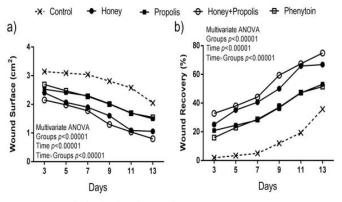

Figure 1. (a) Wound surface size evaluation in the 3^{rd} , 5^{th} , 7^{th} , 9^{th} , 11^{th} and 13^{th} days of study and comparing with Control group. (b) Comparing wound recovery percentage between control and experimental groups in the 3^{rd} , 5^{th} , 7^{th} , 9^{th} , 11^{th} and 13^{th} days of study / *Significant differences between experimental groups and control group (a),(b), ($P \le 0.05$)

In a microscopic examination of the samples, findings showed that the number of fibroblasts, macrophages, neutrophils and collagen fibers in the honey propolis combined experimental group and control group had a significant difference (P<0.001) (Table1). In this study, the number of vessels was

significantly (P < 0.05) higher in the propolis honey combined group (Table2). In the second experimental group, increased collagen and cellular activity (Figure 2). A significant increase of fibroblast cells in the experimental group (Table2) (P < 0.001).

		Indices				
Day	Groups	Fibroblast	Macrophages	Neutrophils	Vascular	
		Mean ± SE	Mean ± SE	Mean ± SE	Mean ± SE	
4 th Day	Control	70.00 ± 2.02	$5.20 \pm .37$	20.00 ± 1.00	$4.20\pm.37$	
	Honey	85.00 ± 0.71	$8.00 \pm .32$	$16.00 \pm .71$	$8.80\pm.58$	
	Propolis	80.00 ± 1.14	$7.00 \pm .71$	$14.00\pm.71$	$7.00 \pm .71$	
	Honey+Propolis	90.00 ± 0.71	$10.00\pm.63$	$10.00\pm.71$	$10.00\pm.71$	
	Phenytoin	80.00 ± 1.45	$8.00 \pm .32$	$16.00 \pm .32$	$8.00 \pm .32$	
7 th Day	Control	102.00 ± 0.71	$4.40 \pm .40$	$19.00\pm.71$	$8.00\pm.32$	
	Honey	152.40 ± 2.06	$7.20 \pm .58$	$15.00 \pm .71$	$12.80\pm.58$	
	Propolis	143.00 ± 1.00	$6.20 \pm .37$	$12.00\pm.71$	$11.00 \pm .32$	
	Honey+Propolis	167.80 ± 0.86	$7.80 \pm .37$	$8.00 \pm .71$	$14.00 \pm .32$	
	Phenytoin	150.00 ± 1.00	$7.40 \pm .24$	$16.00 \pm .71$	$11.80\pm.37$	
14 th Day	Control	98.00 ± 0.32	$3.00 \pm .32$	$8.00 \pm .71$	$7.00 \pm .32$	
	Honey	149.00 ± 1.26	$2.00 \pm .32$	$4.00 \pm .32$	$12.00 \pm .63$	
	Propolis	139.80 ± 0.80	$.80 \pm .37$	$3.00 \pm .32$	$10.20\pm.37$	
	Honey+Propolis	160.60 ± 0.98	$.40 \pm .24$	$2.00 \pm .32$	$12.00 \pm .32$	
	Phenytoin	145.20 ± 0.49	$.80 \pm .37$	$4.80\pm.58$	$10.00 \pm .32$	
Between-Groups <i>P</i> -value		< 0.000001	0.000002	< 0.000001	< 0.000001	
Within-Groups (time) <i>P</i> -value		< 0.000001	< 0.000001	< 0.000001	< 0.000001	
Time*Groups ANOVA <i>P</i> - value		<0.000001	< 0.000001	0.003901	0.809110	

Table 2. Histological parameters of wound healing in the Control, Honey, Propolis, Honey+Propolis and Phenytoin groups (P≤0.05)

The average and standard deviation of wound surface during the fourth, seventh and fourteenth days in different experimental groups were recorded in Table1.

Discussion

Wound healing is a process that occurs after skin

236 Acta Medica Iranica, Vol. 54, No. 4 (2016)

injury. Wound healing is divided into three phases ofinflammation, proliferation, and remodeling (reconstruction). Immediately after a skin ulcer, cell reaction occurs. Initially blood clotting and degranulation of mast cells occur. Then different chemical mediators are released, and finally inflammation phase occurs (1). In inflammatory phase

which begins a few hours after injury, primarily neutrophils are released and followed by macrophages, reached to a maximum amount (12). Honey contains moisture absorption properties that can reduce edema of the wound. This results in faster healing and early proliferation phase of inflammation process (10-12). Antibacterial effect of propolis is related to its flavonoids, circular acids, and esters (18). One of propolis feature is its anti-inflammatory properties. Caffeic acid and flavonoids reduce the inflammatory response by inhibiting the production of prostaglandins by blocking the lipoxygenase activity leading to immune cells and phagocytes stimulation and make effective antiinflammatory and analgesic mechanisms similar to aspirin and with fewer side effects (18,20,21). Bioflavonoids in propolis halt an exodus of inflammatory mediators from mast cells and thereby inhibit the inflammation and allergic reaction (22). Proliferation phase begins after the inflammatory phase and fibroblasts are activated in the wound area. Hydrogen peroxide is produced by honey with its insulin-like properties and causes stimulation, cell proliferation and angiogenesis in the wound bed.

Furthermore, it has an important role in the elimination of microbial agents (4-5,23). Lactate synthesis and released mediators from macrophages lead to fibroblasts proliferation, and new blood vessels are formed (16). Angiogenesis is an important factor in wound healing process. The growth of blood vessels in propolis honey combined groups in comparison with control group had an increasing trend to nutrition, oxygenation, cell proliferation and ultimately accelerate wound healing (13-14, 23). Research has shown that honey can accelerate angiogenesis and granulation tissue formation in the wound area (9,15). In this study, the number of vessels was significantly higher in the propolis honey combined group (Table2).

Honey through increasing angiogenesis makes nutrient and oxygen available to fibroblasts, and its acidic PH releases oxygen from hemoglobin and leads to increased activity of fibroblasts and collagen formation (Table2). "As angiogenesis is accelerated so recovery of wound occurs early" (8,10). In the experimental honey propolis combined group, the synergistic effect of this two increased collagen and cellular activity (Figure 2).

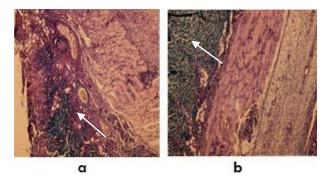

Figure 2. Microscopic view of open cutaneous wounds: (a) Control group, the number of collagen fibers are lesser than the experimental honey propolis combined group in this photomicrograph (b) Combined honey propolis group, the number of collagen fibers are more than the control group in this photomicrograph (specific staining, Masson's trichrome *10)

A significant increase of fibroblast cells in the experimental group showed a positive effect of Honey and propolis on the proliferative phase of wound healing process (Table2). Fibroblasts synthesized part of the extracellular matrix. such as fibronectin and proteoglycans. They provided suitable migration and proliferation of cells (9-14). Fibroblasts were then synthesized collagen, Majtan.et al., reported that the proliferation of fibroblasts in the group treated with honey was increased as compared with control group. Similarly, results in we found in this research (16). In the review of the fourth day's samples, the numbers of fibroblasts in experimental groups in comparison with control group indicated that the proliferative phase

began earlier in experimental groups while the control group was still in the inflammatory phases (Table2). Increased numbers of fibroblasts caused an increase in collagen which was the main cause to reduce the size of the wound (Table1, Figure1). Propolis is due to vitamin B complex, provitamin A, Arginine and various minerals and also Bioflavonoids, and it contributes to the production of collagen, so wound healing would be faster. Kujumgiev *et al.*, showed that the use of propolis with antibiotics improved its antibacterial effect and it seemed that they have had a synergistic effect (18). Flavonoids in honey and propolis stimulate the immune system and increase its antibiotic properties. Reducing the size of the wound and restoring it caused to reducing

Synergistic effect of honey and propolis

inflammation, infection and activation of fibroblasts to produce collagen fibers. The percentage and rate of wound healing in the combined propolis honey experimental group was significant (Figure 1), and there was a synergistic effect between honey and propolis. Application of combined honey and propolis accelerated wound healing process, shortened inflammatory phase, and increased tissue granulation and angiogenesis.

Acknowledgment

This project was supported by Vice Chancellor for Research at Tehran University of Medical Sciences and School of Pharmacy; Medicinal Plants Research Center.

References

- Pazyar NY, Yaghoobi R, Rafiee E, et al. A Skin wound healing and phytomedicine: a review. Skin Pharmacol Physiol 2014;27(6):303-10.
- Bergman A, Yanai J, Weiss J, et al. Acceleration of wound healing by topical application of honey: an animal model. Am J Surg 1983;145(3):374-6.
- Holland LC, Norris JM. Medical grade honey in the management of chronic venous leg ulcers. Int J Surg 2015;20(1):17-20.
- Pruitt KM, Tenovuo JO, editors. The lactoperoxidase system. Chemistry and biological significance. 1st ed. Boca Raton: CRC Press; 1985.
- 5. Armon PJ. The use of honey in the treatment of infected wounds. Trop Doct 1980;10(2):91.
- Cooke J, Dryden M, Patton T, et al. The antimicrobial activity of prototype modified honey that generate reactive oxygen species (ROS) hydrogen peroxide. BMC Res Notes 2015;8(1):20.
- Khan F, Hill J, Kaehler S, et al. Antimicrobial properties and isotope investigations of South African honey. J Appl Microbiol 2014;117(2):366-79.
- Burlando B, Cornara L. Honey in dermatology and skin care: a review. J Cosmet Dermatol 2013;12(4):306-13.
- Abuharfeil N, Al-Oran R, Abo-Shehada M, The effect of bee honey on the proliferative activity of human B-and Tlymphocytes and the activity of phagocytes. Food Ggricult Immunol 1999;11(2):169-77.
- Raynaud A, Ghezali L, Gloguen V, et al. Honey-induced macrophage stimulation: AP-1 and NF-κB activation and cytokine production are unrelated to LPS content of honey. Int Immunopharmacol 2013;17(3):874-9.
- Yaghoobi R, Kazerouni A, Kazerouni O. Evidence for clinical use of honey in wound healing as an anti-bacterial, anti-inflammatory anti-oxidant and anti-viral agent: A

review. Jundishapur J Nat Pharm Prod 2013;8(3):100-4.

- 12. Sell SA, Wolfe PS, Spenec AJ, et al. A preliminary study on the potential of manuka honey and platelet-rich plasma in wound healing. Int J Biomater 2012;2012:313781.
- Ranzato E, Martinotti S, Burlando B. Epithelial mesenchymal transition traits in honey- driven keratinocyte wound healing: Comparison among different honeys. Wound Repair Regen 2012;20(5):778-85.
- Lien YH, Tseng MM, Stern R. Glucose and glucose analogs modulate collagen metabolism. Exp Mol Pathol 1992;57(3):215-21.
- Molan PC. Honey as a topical antibacterial agent for treatment of infected wounds. World Wide Wounds 2001:1-13.
- Majtan J. Honey: an immunomodulator in wound healing. Wound Repair Regen 2014;22(2):187-92.
- 17. Stojko A, Scheller S, Szwarnowiecka I, et al. Biological properties and clinical application of propolis. VIII. Experimental observation on the influence of ethanol extract of propolis (EEP) on the regeneration of bone tissue. Arzneimittelforschung 1977;28(1):35-7.
- Kujumgiev A, Tsvetkova I, Serkedjieva Y, et al. Antibacterial, antifungal and antiviral activity of propolis of different geographic origin. J Ethnopharmacol 1999;64(3):235-40.
- Wagh VD. Propolis: a wonder bees product and its pharmacological potentials. Adv Pharmacol Sci 2013;2013:308249.
- Berretta AA, Nascimento AP, Bueno PC, et al. Propolis standardized extract (EPP-AF®), an innovative chemically and biologically reproducible pharmaceutical compound for treating wounds. Int J Biol Sci 2012;8(4):512-21.
- McLennan SV, Bonner J, Milne S, et al. The anti- inflammatory agent Propolis improves wound healing in a rodent model of experimental diabetes. Wound Repair Regen 2008;16(5):706-13.
- Volpert R, Elstner EF. Biochemical activities of propolis extracts. I. Standardization and antioxidative properties of ethanolic and aqueous derivatives. Z Naturforsch C 1993;48(11-12):851-7.
- 23. Lima LD, Andrade SP, Campos PP, et al. Brazilian green propolis modulates inflammation, angiogenesis and fibrogenesis in intraperitoneal implant in mice. BMC Complement Altern Med 2014;14(1):177.
- 24. Noori A, Al-Ghamdi A, Ansari MJ, et al. Synergistic effects of honey and propolis toward drug multi-resistant Staphylococcus aureus, Escherichia coli and Candida albicans isolates in single and polymicrobial cultures. Int J Med Sci 2012;9(9):793-800.
- 25. Khalil AT, Khan I, Ahmad K, et al. Synergistic antibacterial effect of honey and Herba Ocimi Basilici

against some bacterial pathogens. J Tradit Chin Med 2013;33(6):810-4.

26. Khalil AT, Khan I, Ahmad K, et al. Synergistic

antibacterial effect of honey and Herba Ocimi Basilici against some bacterial pathogens. J Tradit Chin Med 2013;33(6):810-4.