Strongyloides stercoralis Larvae in Bronchoalveolar Lavage Fluid in the Asthmatic Patient: A Case Report

Seyed Amir Miratashi Yazdi¹, Elham Nazar²

¹ Department of General Surgery, Sina Hospital, Tehran University of Medical Sciences, Tehran, Iran ² Department of Pathology, Sina Hospital, Tehran University of Medical Sciences, Tehran, Iran

Received: 04 Mar. 2021; Accepted: 21 Aug. 2021

Abstract- *Strongyloides stercoralis* is a common cause of gastrointestinal infection. Symptoms are usually mild, but in the setting of impaired host immunity, severe and disseminated illnesses may occur. The present report describes a male patient with a history of asthma and corticosteroid therapy, now presented with dyspnea and abdominal pain. Examinations show *Strongyloides stercoralis* larvae in Bronchoalveolar lavage fluid specimens. The patients who have undergone immunosuppressive therapy are highly indicated for *Strongyloides stercoralis* screening which prevents hyperinflation in endemic areas.

© 2021 Tehran University of Medical Sciences. All rights reserved. *Acta Med Iran* 2021;59(9):560-563.

Keywords: Strongyloides stercoralis; Asthma; Hyperinfection

Introduction

Strongyloides stercoralis is an intestinal nematode of humans that infects tens of millions of people universally (1). The Strongyloides stercoralis is a soil-transmitted threadworm that is one of the mainly ignored helminth infections (2). Once the larvae go through the skin, they pass through the bloodstream, incoming the alveolar space of the lungs; this lung migration can cause pneumonitis, but mainly generally is clinically asymptomatic. Larvae are followed by expectorated, moving during the trachea, and then swallowed. The larvae mature into adult worms, mate, and discharge eggs in the gastrointestinal tract (3). Infection frequently consequences in asymptomatic chronic disease of the bowel, which can continue unnoticed for decades (4). Strongyloides is a distinctive parasite that can reason a hyperinfection syndrome and disseminated infection numerous years after the experience (5). Risk factors for infection consist of living in an endemic area, chronic malnutrition, malignancies, organ transplantation, diabetes mellitus, chronic obstructive pulmonary disease (COPD), alcoholism, chronic renal failure, and breast milk from a contaminated mother (6). The autoinfection cycle of this parasite becomes awesome, with larvae invading almost every organ, especially in patients with hematologic malignancies (particularly lymphoma), medically induced immune suppression (e.g., transplant recipients), or under corticosteroids therapy (7). Clinical examination recognized a high incidence of different pathologies and accepted tendencies to the worse health situation in helminth-infected persons (8).

Case Report

A 42-year-old male patient with a history of asthma disease from 8 years ago and corticosteroid therapy was referred to the pulmonary department of Shariati Hospital, affiliated to TUMS, in March 2019. The chief complaint of the patient was abdominal pain, weight loss, and anorexia from one month ago with exacerbation of dyspnea and accelerated asthmatic attack. His job was as a barber and lived in Rasht (one of the endemic areas in Iran (9)). The patient was treated with corticosteroid and bronchodilator drugs from 8 years ago but recently didn't respond to treatment. The patient's family history was unremarkable. Clinical examination showed generalized wheezing in both lungs. Usual biochemistry and blood cell count, as well as urine analysis, were done. All of them were within usual limits. In spiral chest CT scan

Corresponding Author: E. Nazar

Department of Pathology, Sina Hospital, Tehran University of Medical Sciences, Tehran, Iran Tel: +98 9122040686., Fax: +98 2166348500, E-mail address: enazar@sina.tums.ac.ir

without contrast showed bilateral ground-glass opacities in both lung fields with the more nodular appearance in left upper lung that findings were not specific but should be ruled out pneumonia. The patient underwent bronchoscopy, which shows no significant pathologic changes, and bronchoalveolar lavage (BAL) was done and sent to the cytology lab. BAL fluid was centrifuged which two slides and one cell block were prepared and stained by PAP and H and E methods. The cytologic examination of BAL fluid revealed some curved larvae compatible with Strongyloides stercoralis (Figure 1,2). For a definite diagnosis, BAL fluid and stool were sent to the parasitology lab in another special hospital. BAL fluid showed many larvae compatible with Strongyloides stercoralis, but stool examination showed no larvae. After a strongyloidiasis diagnosis, the patient was treated with Ivermectin and dramatically responded to treatment. Follow up the patient showed good recovery in respiratory and gastrointestinal symptoms after treatment. The patient is alive and healthy without major problems three months after diagnosis.

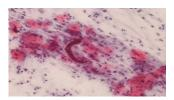

Figure 1. Microscopic examination of BAL fluid centrifuged smear revealed one curved larva compatible with *Strongyloides***Stercoralis** (PAP stain, x400)

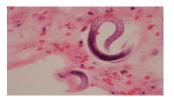

Figure 2. Microscopic examination of BAL fluid cell block preparation revealed few curved larvae compatible with *Strongyloides*Stercoralis (H and E stain, x400)

Discussion

Strongyloides stercoralis is an everywhere soil-transmitted intestinal nematode that is endemic in many areas during both tropical (sub-Saharan Africa, Southeast Asia, Latin America) and moderate regions (the south-eastern USA, some European countries) (10). Classification of infection consists of acute, chronic-uncomplicated, and disseminated forms. Clinical symptoms and signs depend on the exacting organs implicated (11). It is regularly manifested by a 'larva

currens' rash and distinct eosinophilia. The situation is extremely treatable (12). The hyperinfection syndrome happens in immunocompromised patients and is related to glucocorticoid steroid therapy. This predisposition is due to the considerable propagation of larval forms (13). This may happen with no increase of serum IgE level or eosinophilia (14). Eosinophilia is not a requirement; consequently, the diagnosis of strongyloidiasis requires a strong clinically suspicious that is similar to our patient Although pulmonary symptoms strongyloidiasis can be mild, including just cough and bronchospasm, the impending for severe pulmonary disease and adult respiratory distress syndrome is enormous in confident persons at elevated risk for strongyloidiasis, which in our patient showing with exacerbation of asthmatic attacks and dyspnea (16). Also, Strongyloides has a distinctive feature that explains which is that the infection is capable of being long duration because of the 'autoinfection cycle' the eggs formed by the adult female originate while they are motionless in the intestinal lumen, and newborn larvae can go through the last part of the bowel or the perianal skin, restarting the cycle within the human body (17). The diagnosis of Strongyloides stercoralis infection is typically prepared by discovering larvae of the parasite in the feces (18). Serology is more susceptible than fecal examination and culture (19). Examination of sputum and BAL fluid for the parasite is suggested if pulmonary signs are present, similar to our patient, which showing some larvae in BAL fluid (20). Sputum Gram stain may be a helpful method to screen for pulmonary strongyloidiasis in steroid-treated patients with chronic lung disease, for example, asthmatic patients who come from an endemic area (21). In endemic areas of S. stercoralis, pulmonary strongyloidiasis should be careful as a component of a differential diagnosis if chest imaging results resembling alveolar and interstitial shadow patterns or lobar are discovered in pneumonia patients with immunosuppression (22). Strongyloides stercoralis hyperinfection can imitate pulmonary fibrosis without any recognizable reasons and accelerated underlying pulmonary disease (23). In patients treated by immunosuppressive drugs, Strongyloides stercoralis can reason a life-threatening septic shock, with several organ malfunction and invasion (24). If intestinal infection with S. stercoralis is recognized and treated before immunosuppressive therapy is begun and if a high clinically suspicious for the hyperinfection syndrome is maintained while immunosuppressive therapy is given, the mortality from this disease should reduce (25). Ivermectin is the gold standard for treatment and in our patient is a better choice (26). It has been recommended to utilize combined therapy with albendazole and ivermectin pending there is facts that the parasite is eradicated (27). In predominantly complicated positions where either worm suppression is not possible, or reinfection is apparent, short monthly courses of antihelminthic therapy seem to be useful in the prevention of persistent general infection (28).

Although Strongyloides infection is widespread, it is potentially severe if missing untreated, principally in elderly or immunocompromised persons. It is predominantly significant to recognize and treat patients who have Strongyloides if they are expected to undergo immunosuppression by chemotherapy or high-dose steroids, which according to the recurrent study findings, for example, asthmatic patient, even if they are asymptomatic. Thus delayed identification and treatment have life-threatening consequences in patients with situations predisposing to the progress of hyperinfection and dissemination (29).

References

- Keiser PB, Nutman TB. Strongyloides stercoralis in the immunocompromised population. Clin Microbiol Rev 2004;17:208-17.
- Schär F, Trostdorf U, Giardina F, Khieu V, Muth S, Marti H, et al. Strongyloides stercoralis: global distribution and risk factors. PLoS Negl Trop Dis 2013;7:e2288.
- Mejia R, Nutman TB. Screening, prevention, and treatment for hyperinfection syndrome and disseminated infections caused by Strongyloides stercoralis. Curr Opin Infect Dis 2012;25:458-63.
- Ericsson CD, Steffen R, Siddiqui AA, Berk SL. Diagnosis of Strongyloides stercoralis infection. Clin Infect Dis 2001;33:1040-7.
- Segarra-Newnham M. Manifestations, diagnosis, and treatment of Strongyloides stercoralis infection. Ann Pharmacother 2007;41:1992-2001.
- Montes M, Sawhney C, Barros N. Strongyloides stercoralis: there but not seen. Curr Opin Infect Dis 2010;23:500-4.
- Bisoffi Z, Buonfrate D, Montresor A, Requena-Méndez A, Munoz J, Krolewiecki AJ, et al. Strongyloides stercoralis: a plea for action. PLoS Negl Trop Dis 2013;7:e2214.
- Becker SL, Sieto B, Silué KD, Adjossan L, Koné S, Hatz C, et al. Diagnosis, clinical features, and self-reported morbidity of Strongyloides stercoralis and hookworm infection in a co-endemic setting. PLoS Negl Trop Dis 2011;5:e1292.
- 9. Saeidinia A, Tavakoli I, Naghipour MR, Rahmati B, Lahiji

- HG, Salkhori O, et al. Prevalence of Strongyloides stercoralis and other intestinal parasites among institutionalized mentally disabled individuals in Rasht, northern Iran. Iran J Parasitol 2016;11:527-33.
- Fardet L, Genereau T, Cabane J, Kettaneh A. Severe strongyloidiasis in corticosteroid-treated patients. Clin Microbiol Infect 2006;12:945-7.
- 11. Wehner JH, Kirsch CM. Pulmonary manifestations of strongyloidiasis. Semin Respir Infect 1997;12:122-9.
- 12. Gill GV, Welch E, Bailey J, Bell DR, Beeching NJ. Chronic Strongyloides stercoralis infection in former British Far East prisoners of war. Qjm 2004;97:789-95.
- 13. Chu E, Whitlock WL, Dietrich RA. Pulmonary hyperinfection syndrome with Strongyloides stercoralis. Chest 1990;97:1475-7.
- 14. Lessnau KD, Can S, Talavera W. Disseminated Strongyloides stercoralis in human immunodeficiency virus-infected patients: treatment failure and a review of the literature. Chest 1993;104:119-22.
- Mokhlesi B, Shulzhenko O, Garimella PS, Kuma L, Monti C. Pulmonary strongyloidiasis: the varied clinical presentations. Clin Pulm Med 2004;11:6-13.
- Woodring JH, Halfhill 2nd H, Reed JC. Pulmonary strongyloidiasis: clinical and imaging features. AJR Am J Roentgenol 1994;162:537-42.
- 17. Buonfrate D, Formenti F, Perandin F, Bisoffi Z. Novel approaches to the diagnosis of Strongyloides stercoralis infection. Clin Microbiol Infect 2015;21:543-52.
- Bisoffi Z, Buonfrate D, Sequi M, Mejia R, Cimino RO, Krolewiecki AJ, et al. Diagnostic accuracy of five serologic tests for Strongyloides stercoralis infection. PLoS Negl Trop Dis 2014;8:e2640.
- Buonfrate D, Sequi M, Mejia R, Cimino RO, Krolewiecki AJ, Albonico M, et al. Accuracy of five serologic tests for the follow up of Strongyloides stercoralis infection. PLoS Negl Trop Dis 2015;9:e0003491.
- Maayan S, Wormser GP, Widerhorn J, Sy ER, Kim YH, Ernst JA. Strongyloides stercoralis hyperinfection in a patient with the acquired immune deficiency syndrome. Am J Med 1987;83:945-8.
- 21. Smith B, Verghese A, Guiterrez C, Dralle W, Berk SL. Pulmonary strongyloidiasis. Diagnosis by sputum gram stain. Am J Med 1985;79:663-6.
- Namisato S, Motomura K, Haranaga S, Hirata T, Toyama M, Shinzato T, et al. Pulmonary strongyloidiasis in a patient receiving prednisolone therapy. Intern Med 2004;43:731-6.
- 23. Vijayan VK. Parasitic lung infections. Curr Opin Pulm Med 2009;15:274-82.
- 24. Potter A, Stephens D, De Keulenaer B. Strongyloides hyper-infection: a case for awareness. Ann Trop Med

- Parasitol 2003;97:855-60.
- 25. Igra-Siegman Y, Kapila R, Sen P, Kaminski ZC, Louria DB. Syndrome of hyperinfection with Strongyloides stercoralis. Rev Infect Dis 1981;3:397-407.
- 26. Buonfrate D, Requena-Mendez A, Angheben A, Muñoz J, Gobbi F, Van Den Ende J, et al. Severe strongyloidiasis: a systematic review of case reports. BMC Infect Dis 2013;13:78.
- 27. Rodriguez-Hernandez M, Ruiz-Perez-Pipaon M, Canas E, Bernal C, Gavilan F. Strongyloides stercoralis

- hyperinfection transmitted by liver allograft in a transplant recipient. Am J Transplant 2009;9:2637-40.
- 28. Scowden EB, Schaffner W, Stone WJ. Overwhelming strongyloidiasis: an unappreciated opportunistic infection. Medicine (Baltimore) 1978;57:527-44.
- 29. Buonfrate D, Angheben A, Gobbi F, Muñoz J, Requena-Mendez A, Gotuzzo E, et al. Imported strongyloidiasis: epidemiology, presentations, and treatment. Curr Infect Dis Rep 2012;14:256-62.